the nerves

sensory



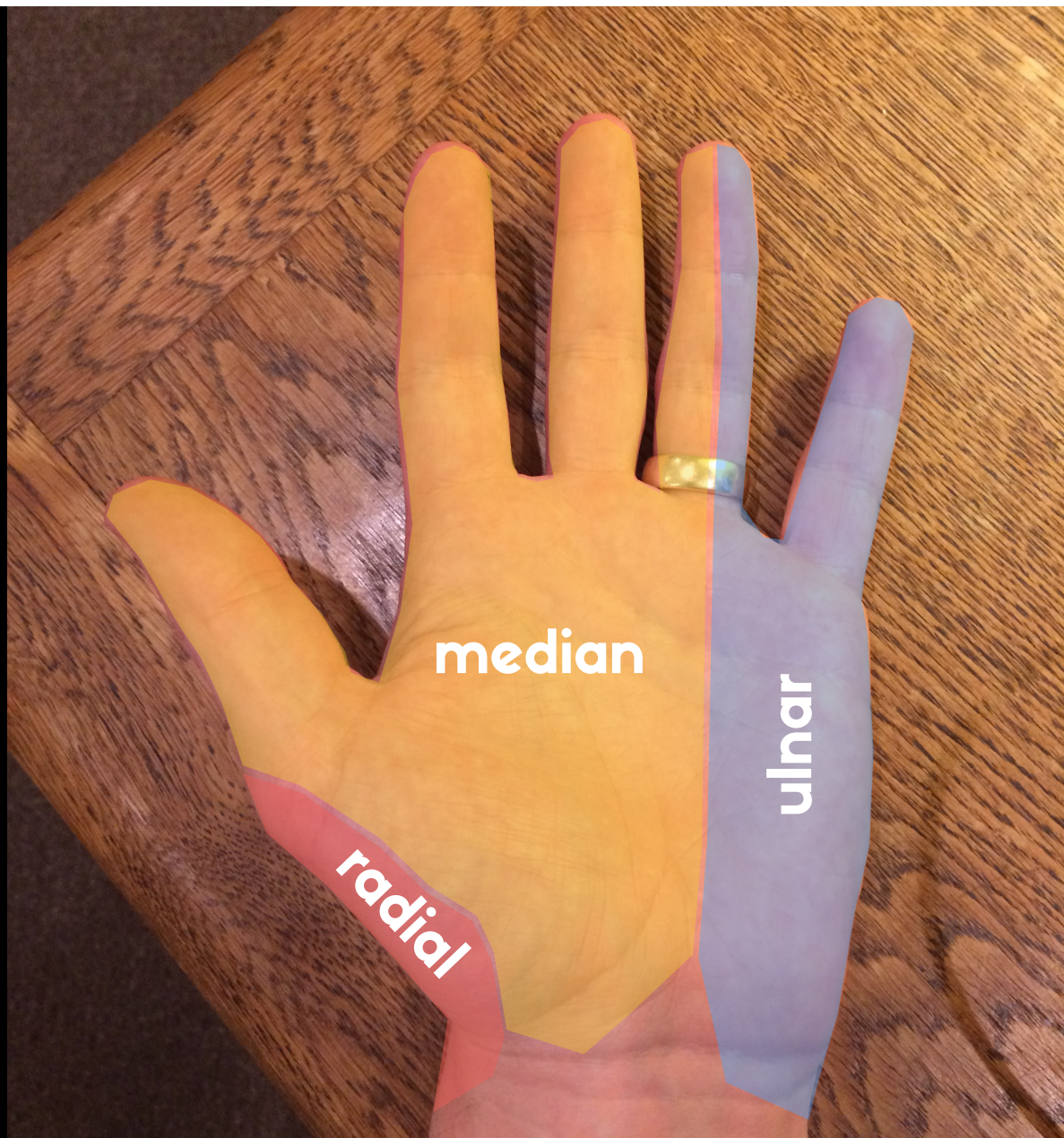

sensors



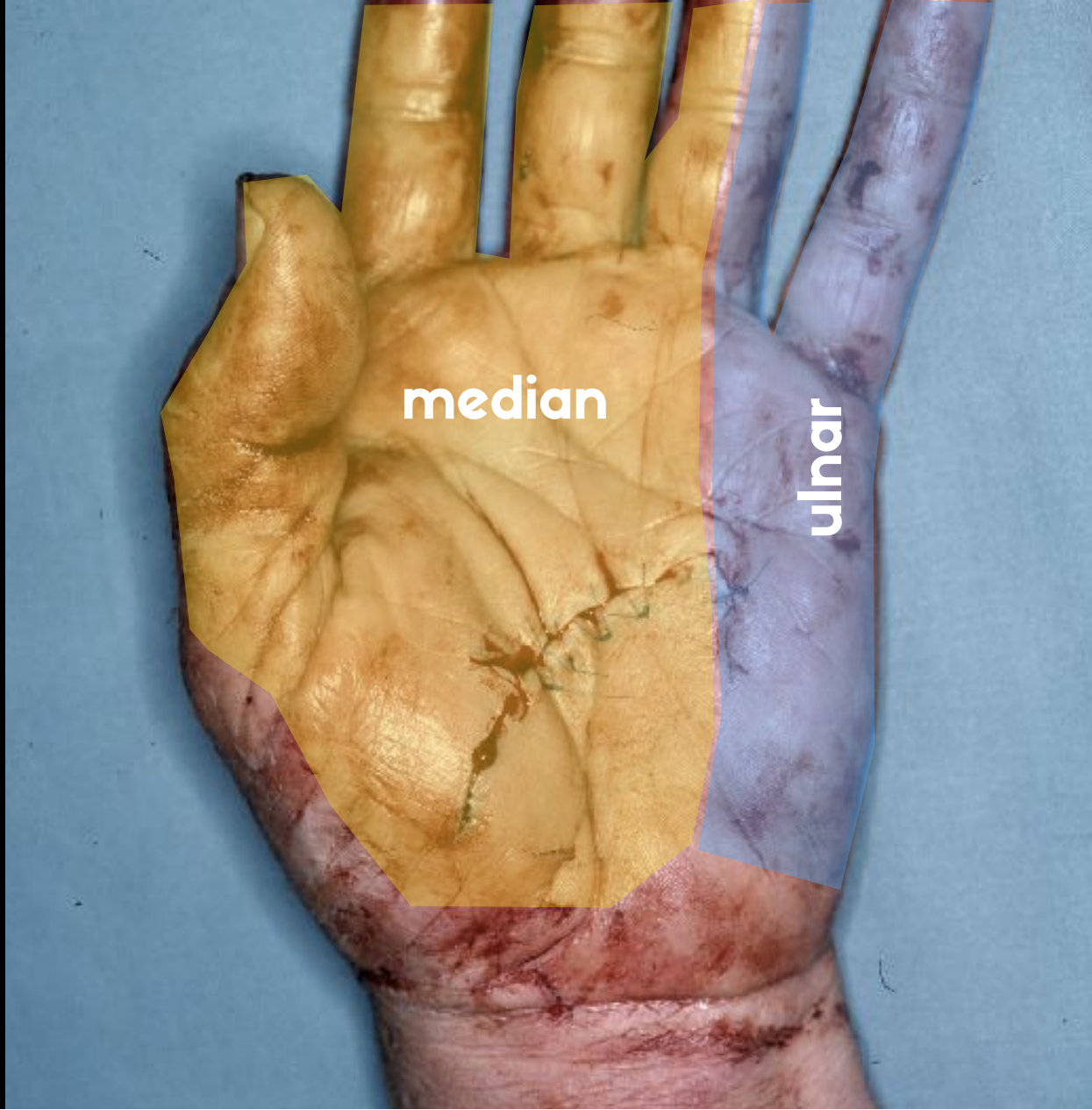

Image Credit: Donnie Ray Jones on Flickr | CC License | <https://www.flickr.com/photos/donnieray/9436653177>



Image Credit: Donnie Ray Jones on Flickr | CC License | <https://www.flickr.com/photos/donnieray/9594141639/in/photostream/>

palmaris longus

flexor carpi radialis

palmaris longus

flexor carpi ulnaris



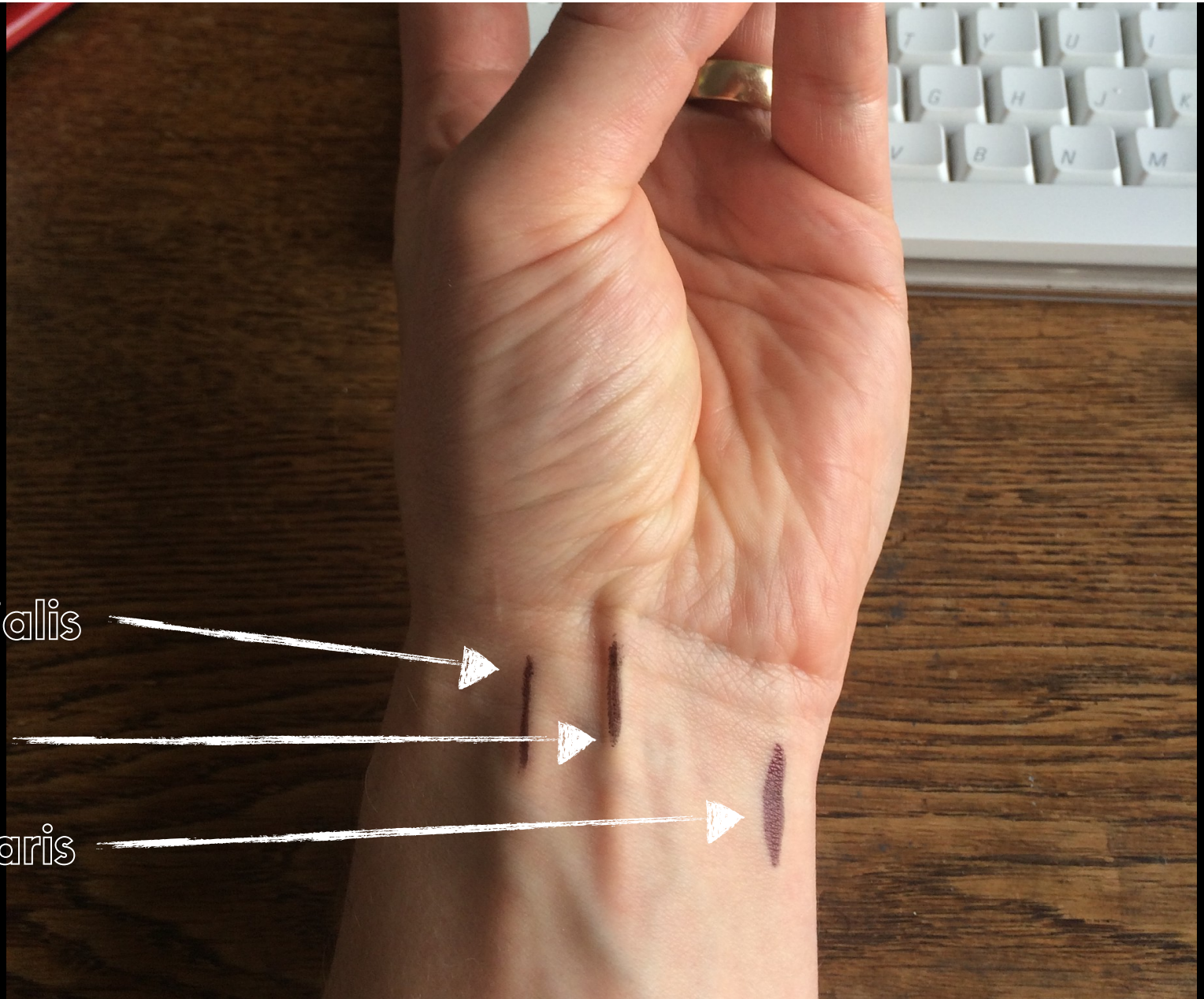

radial artery



ulnar artery



median nerve



ulnar nerve





palmar branch

flexor
pollicis
longus

median nv

profundus
tendons

ulnar nv



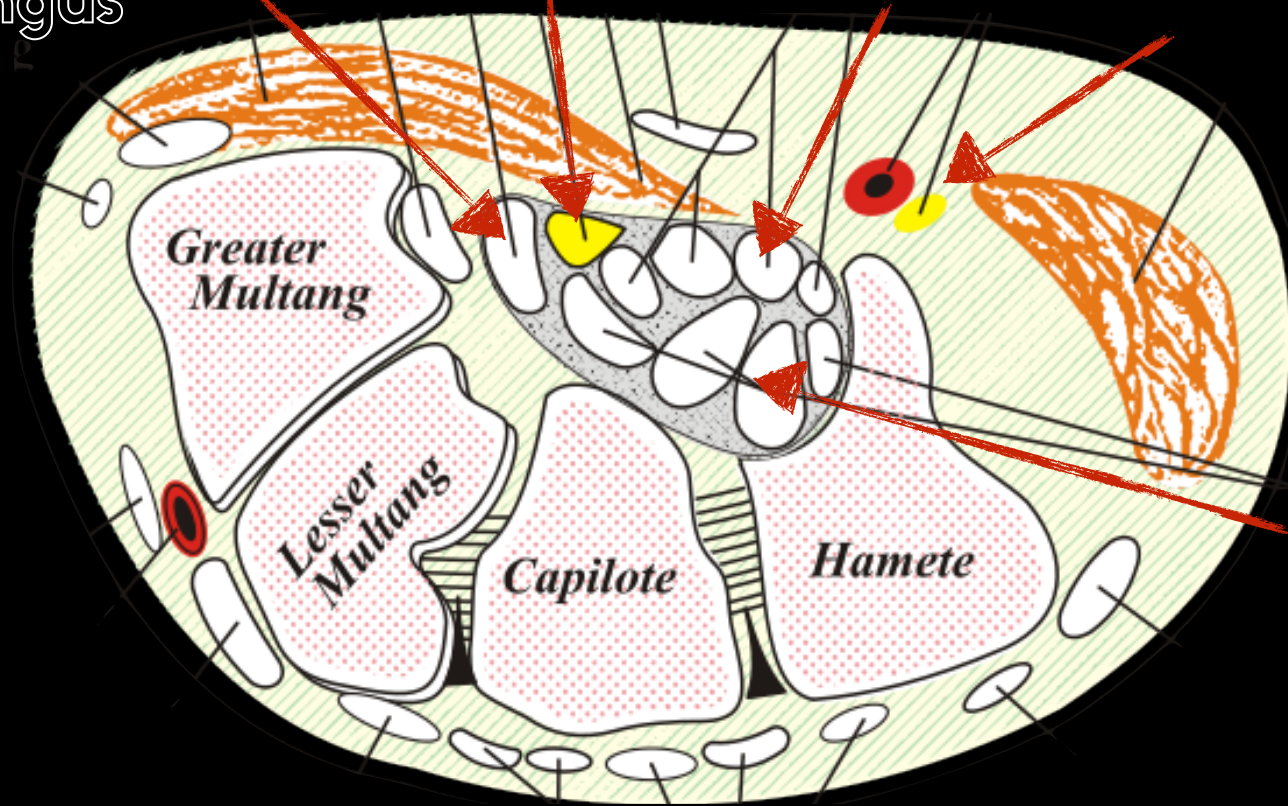

superficialis
tendons



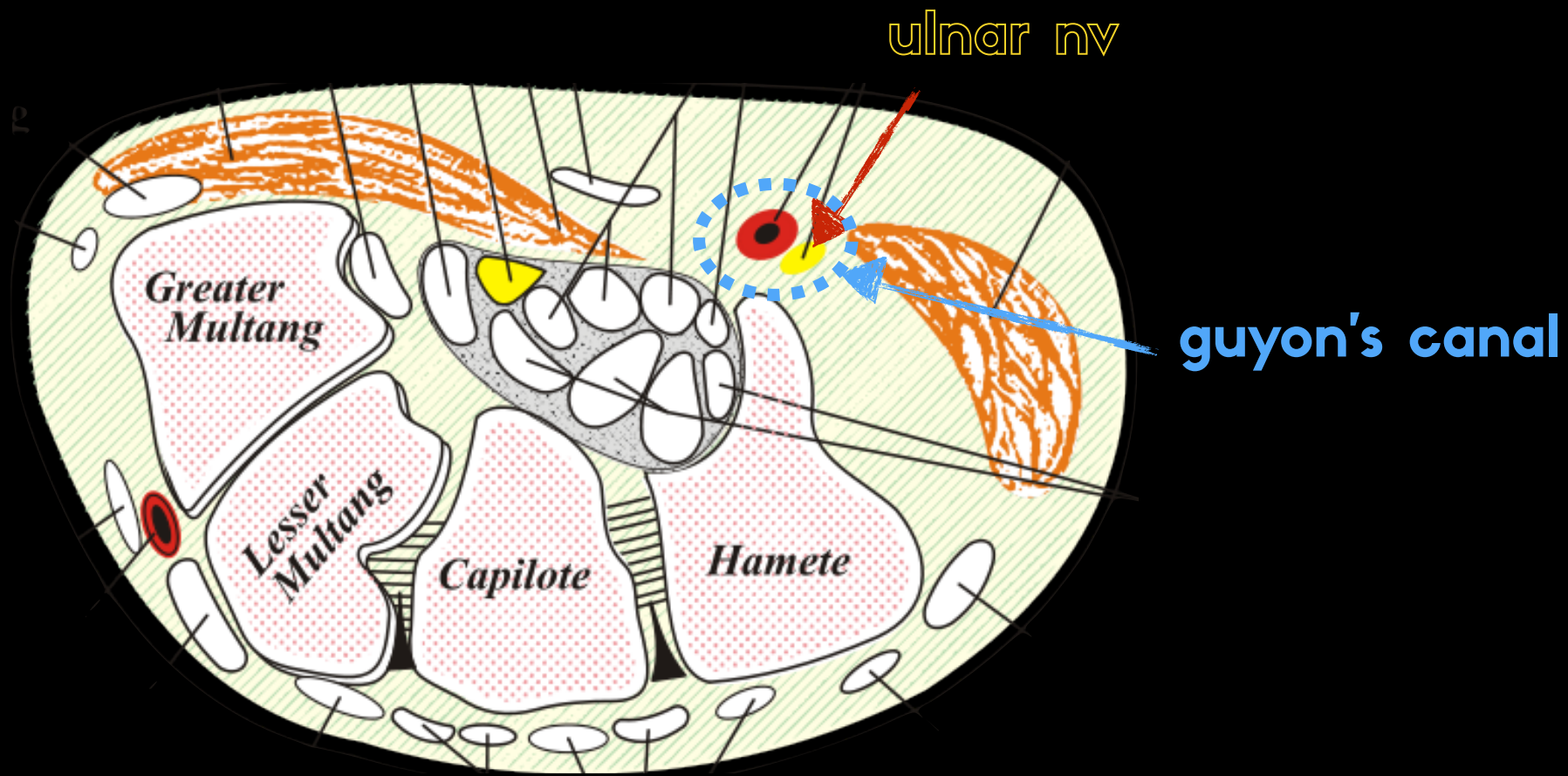

radial nerve



101001101001010



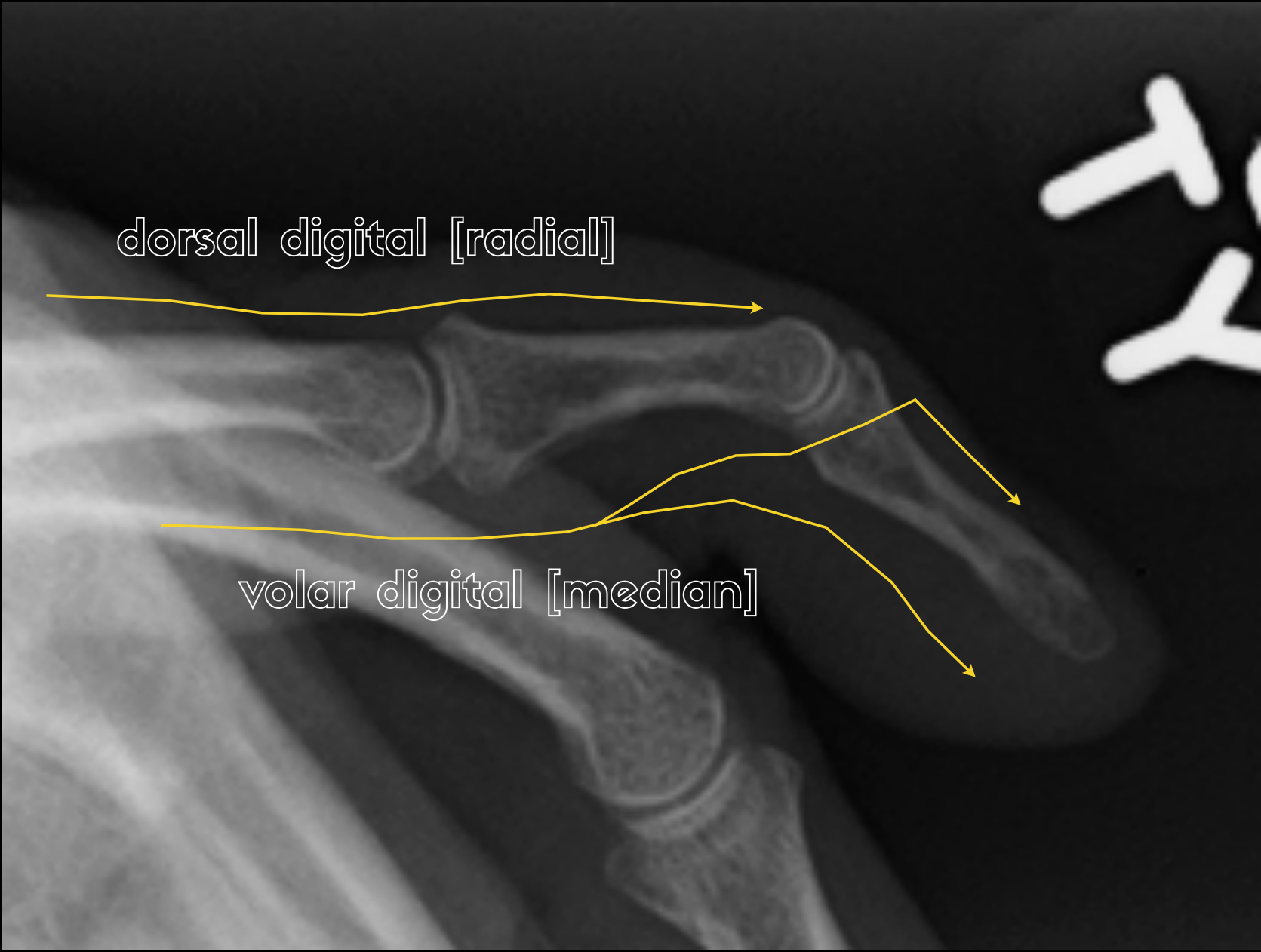

dorsal digital [radial]

volar digital [median]



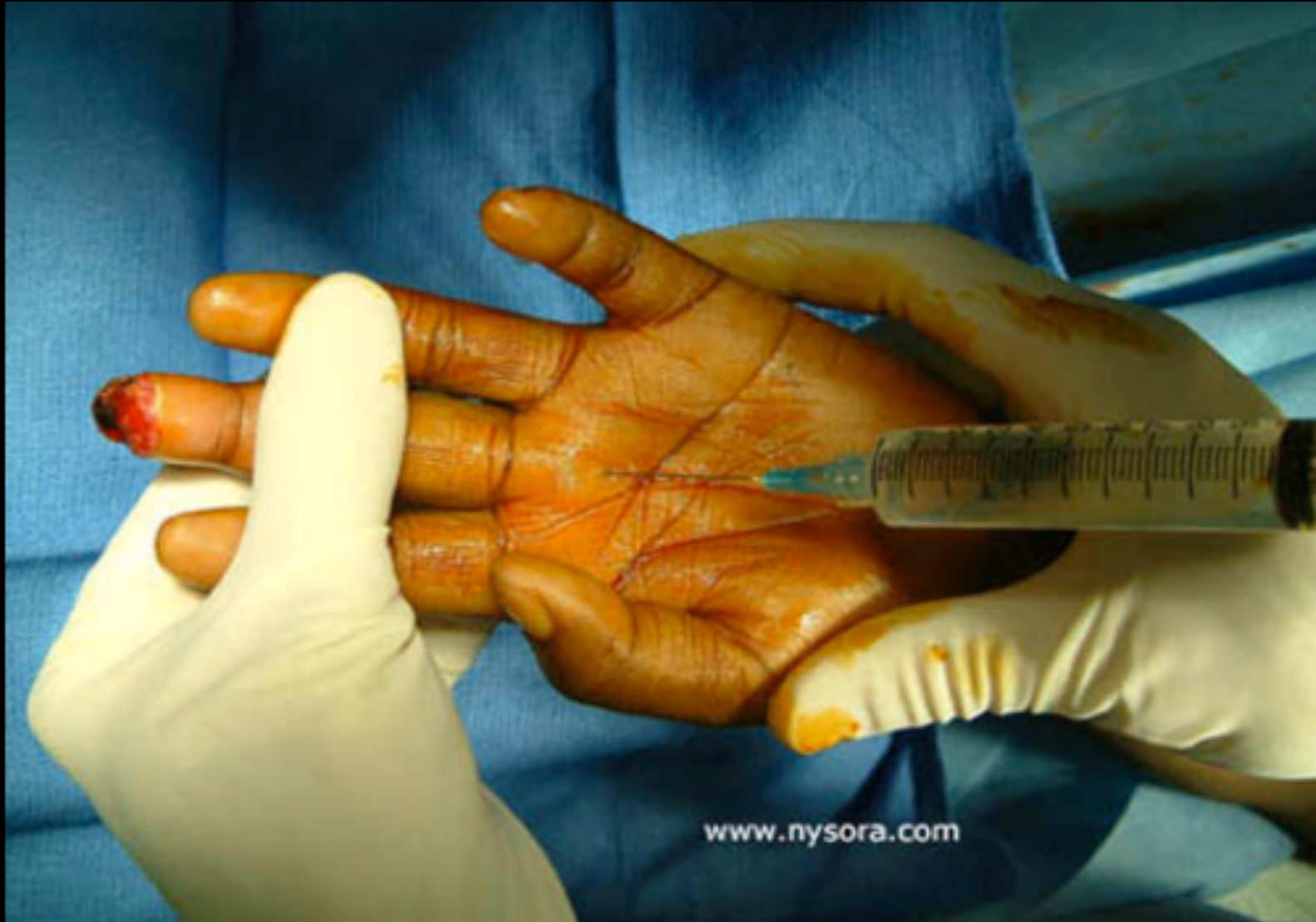

image credit: NYSORA, <http://www.nysora.com/techniques/nerve-stimulator-and-surface-based-ra-techniques/upper-extremitya/3023-digital-nerve-block.html>