the flexor tendons

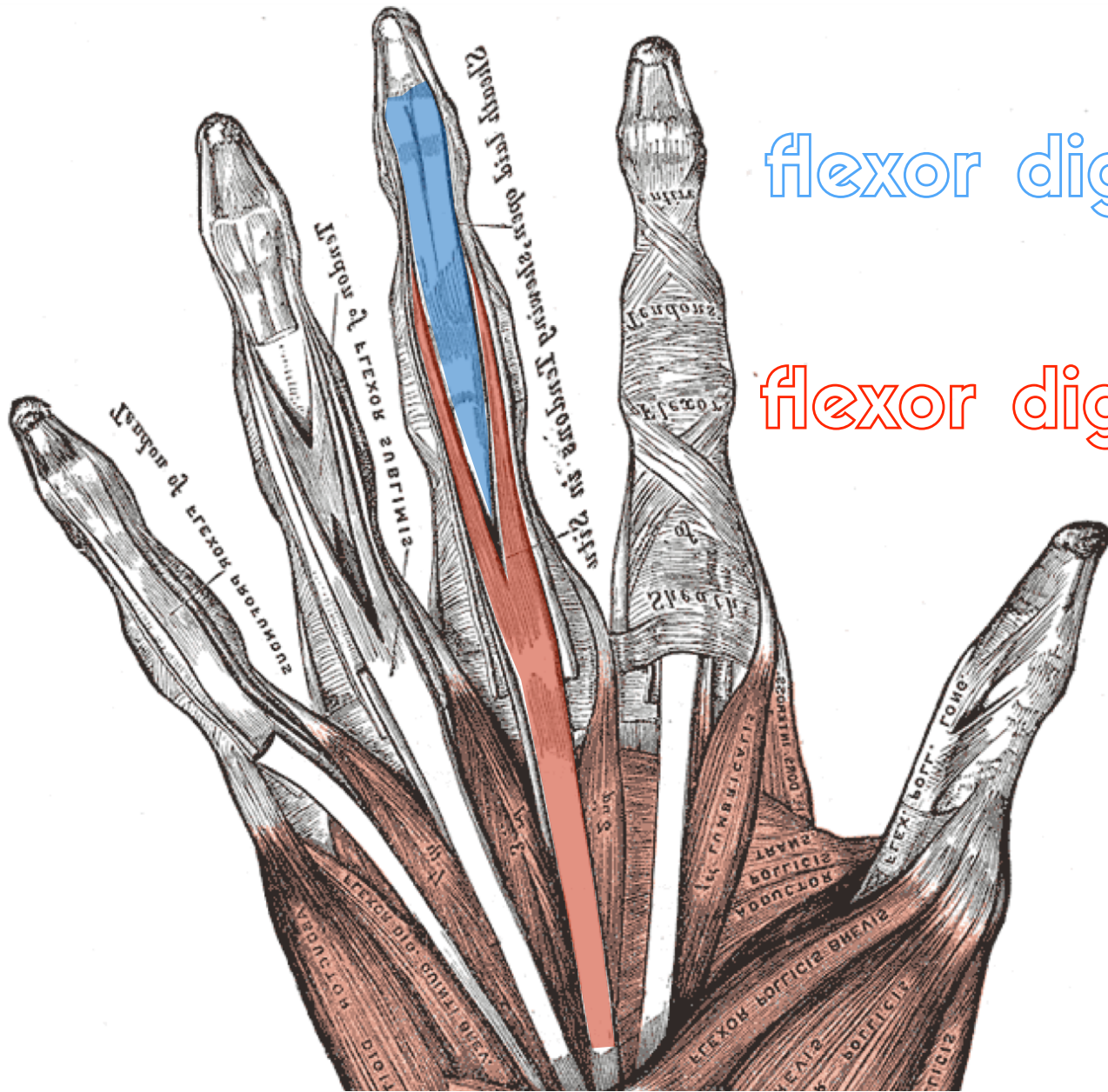

flexor digitorum profundus

flexor digitorum superficialis





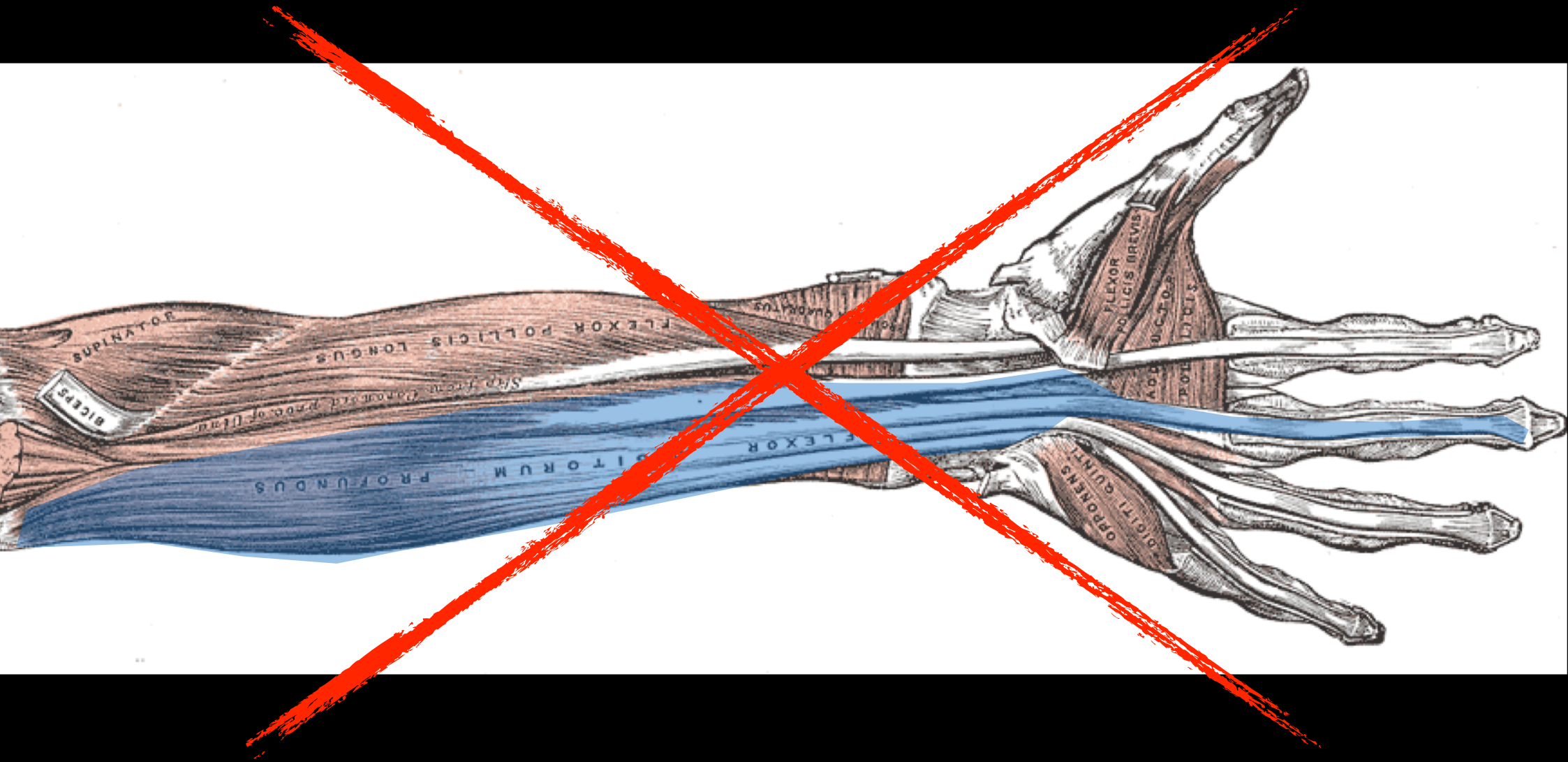

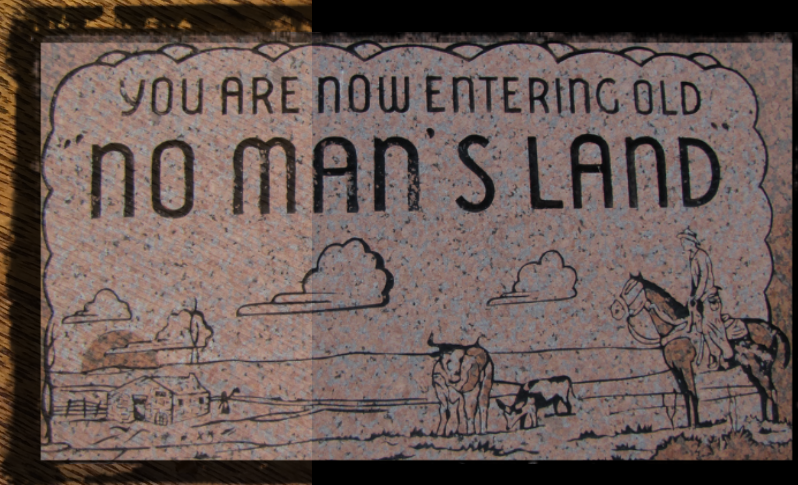

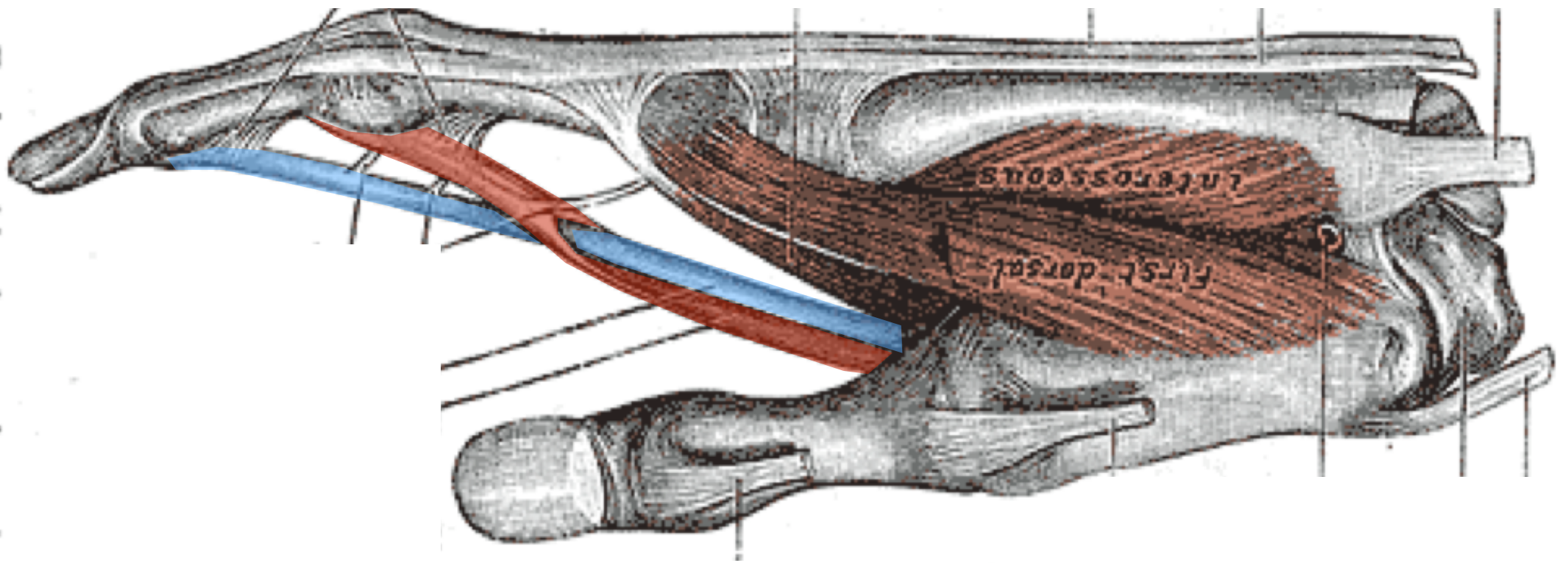

flexor digitorum **profundus**

flexor digitorum **superficialis**

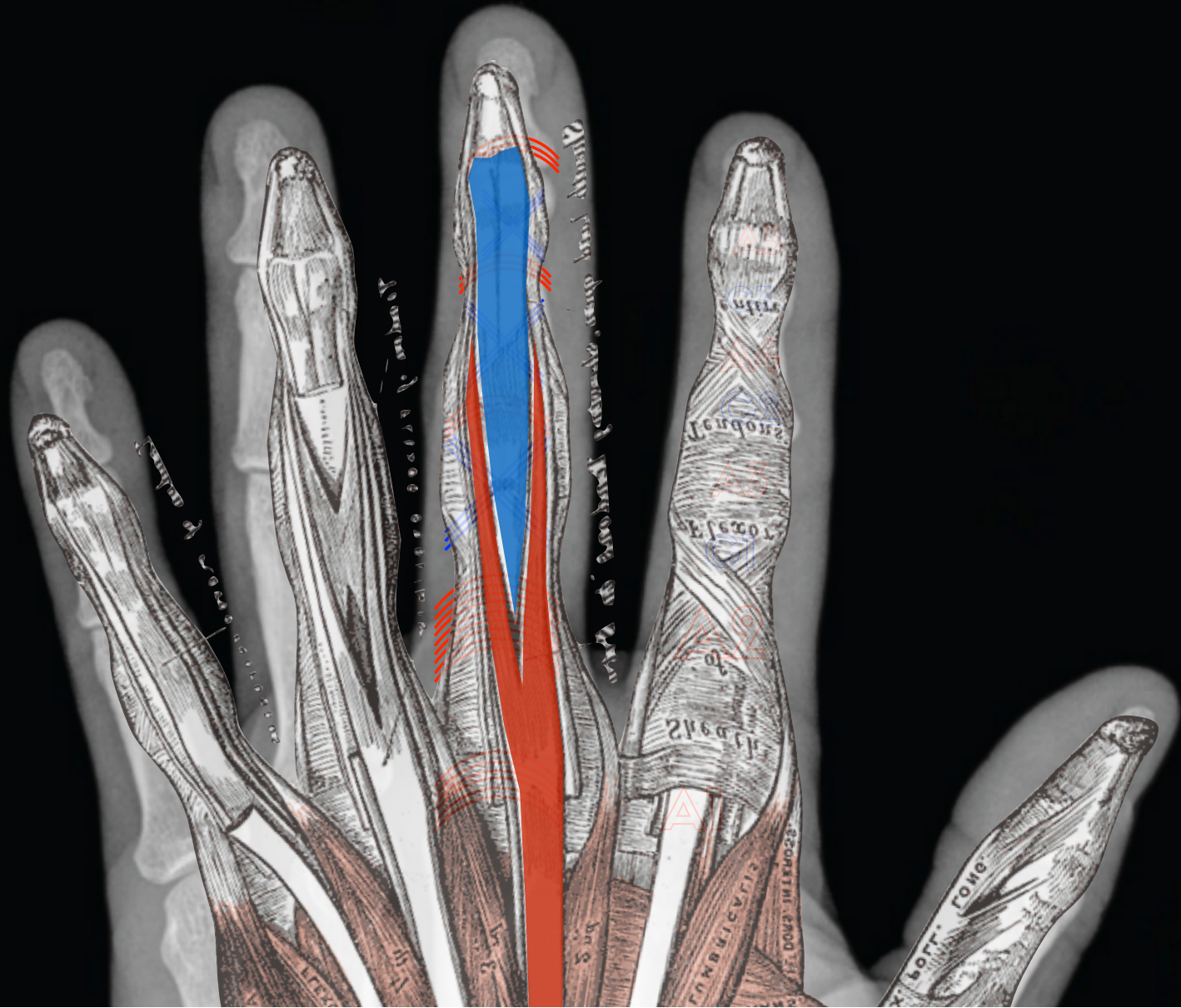

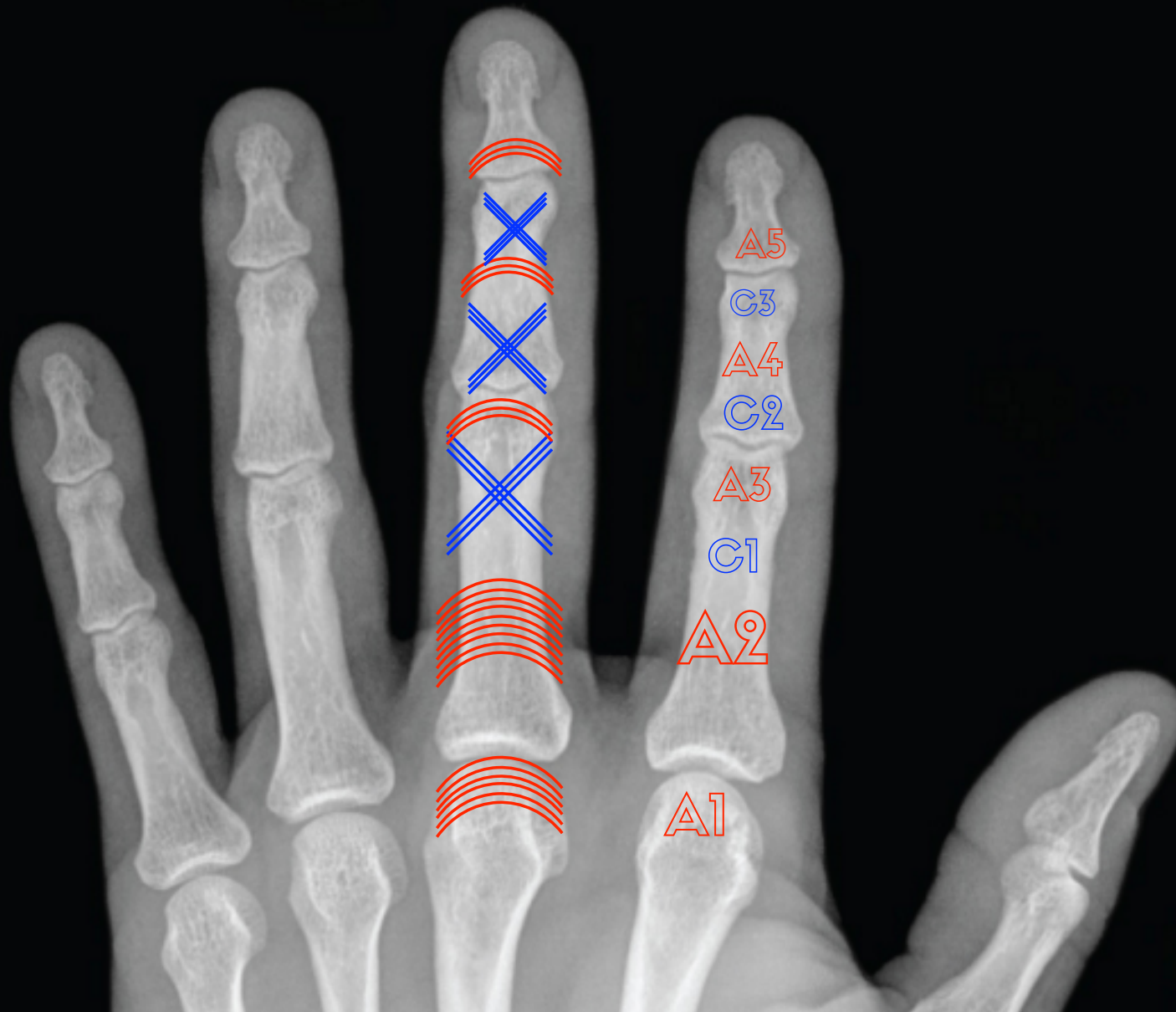

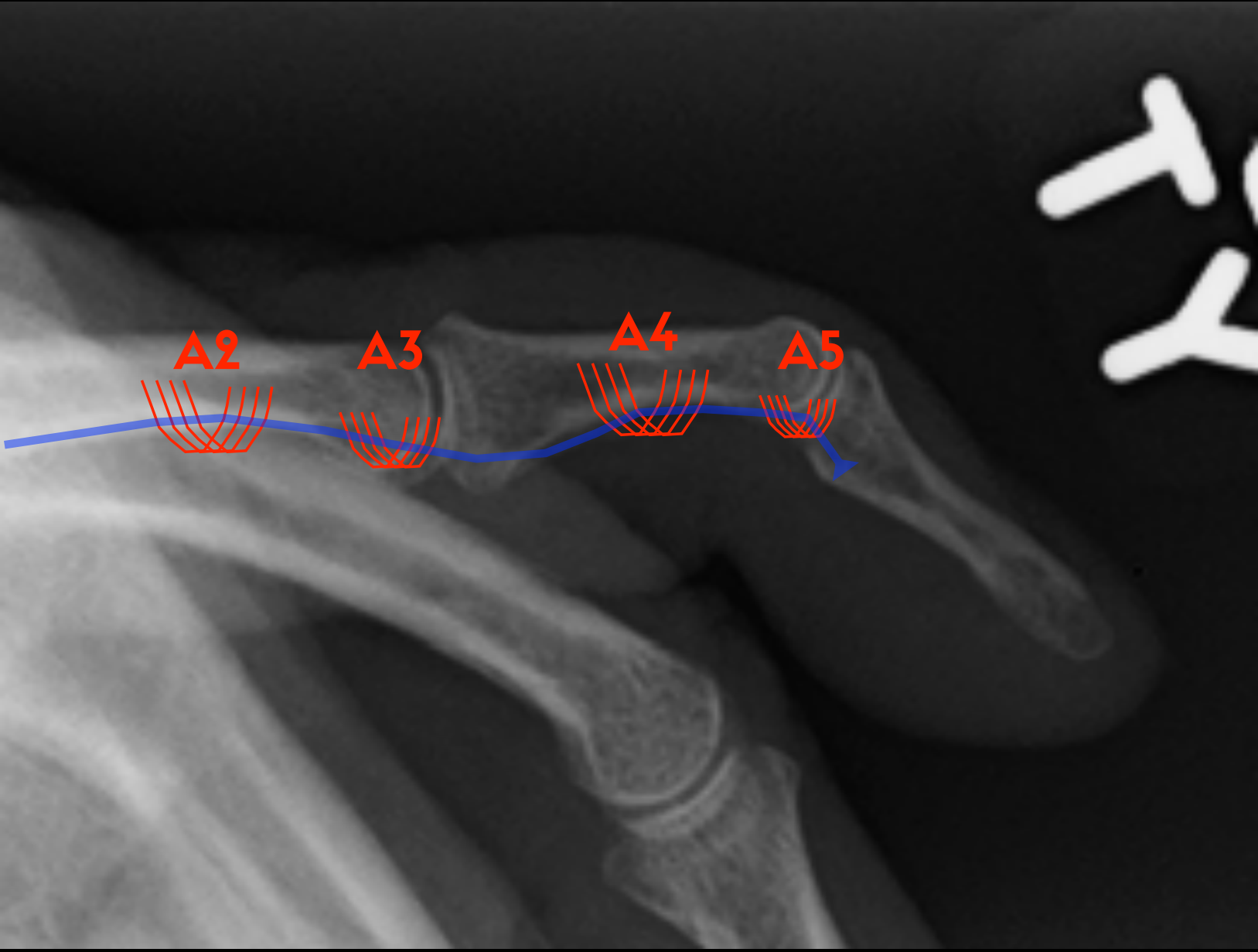

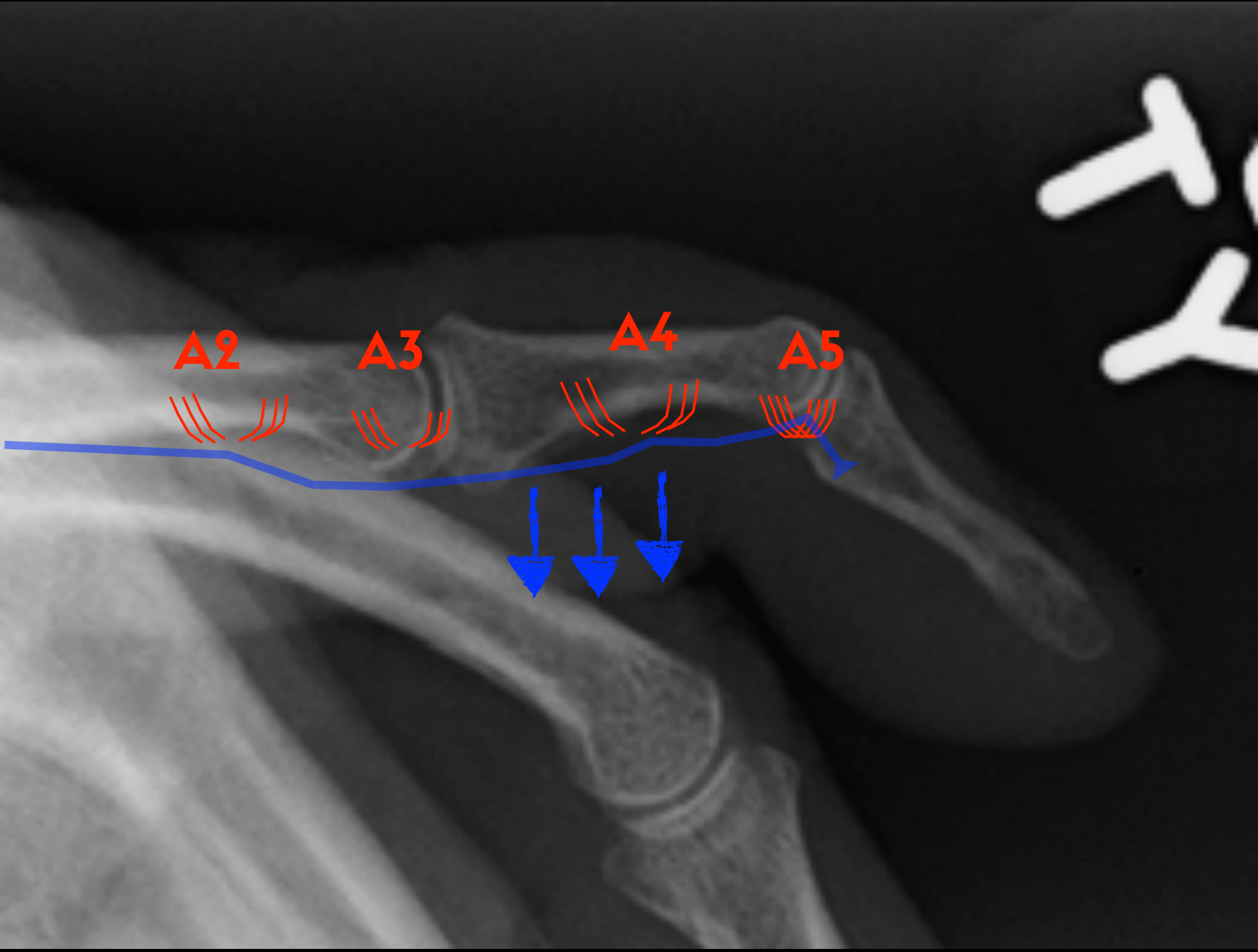

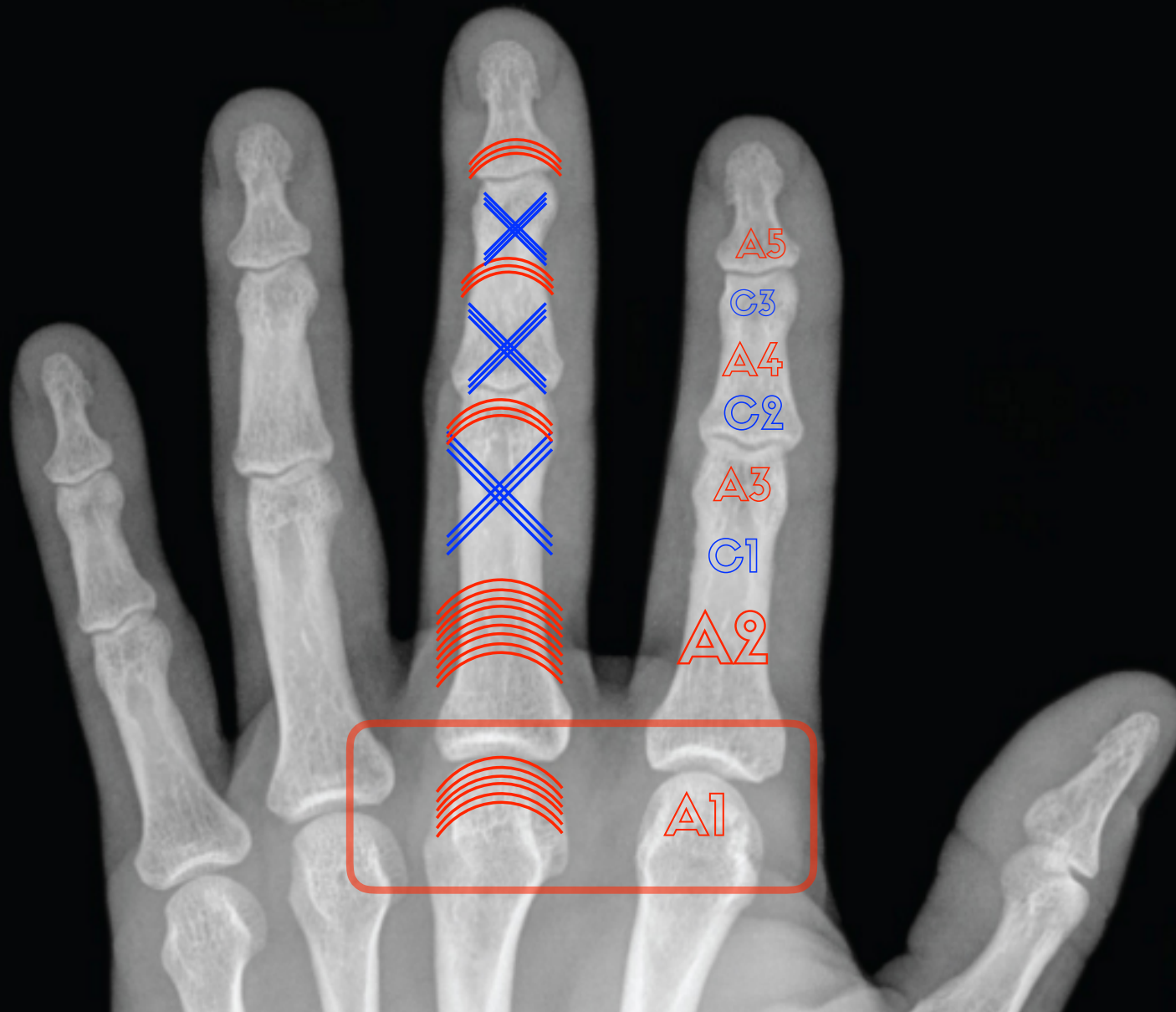

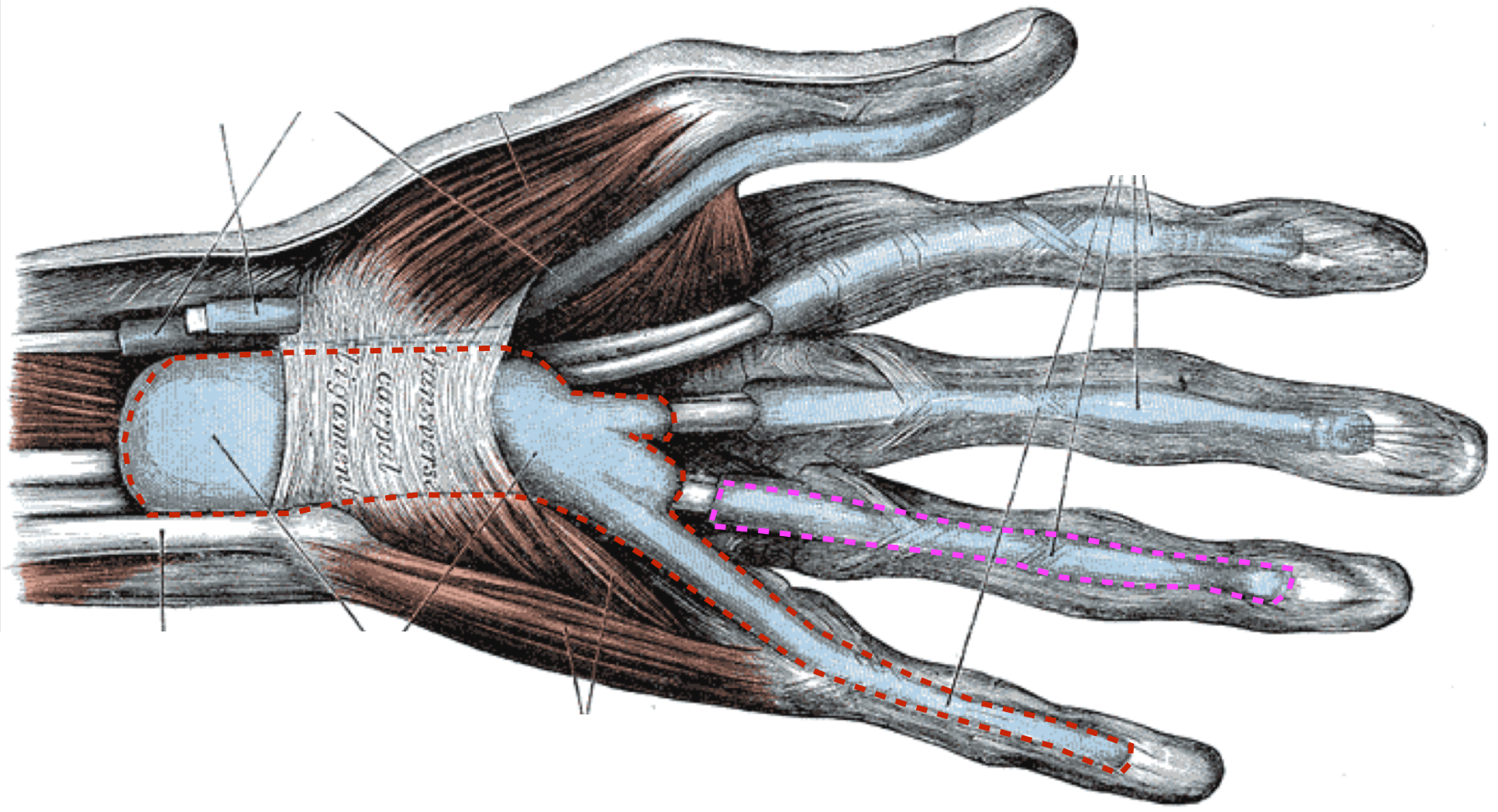

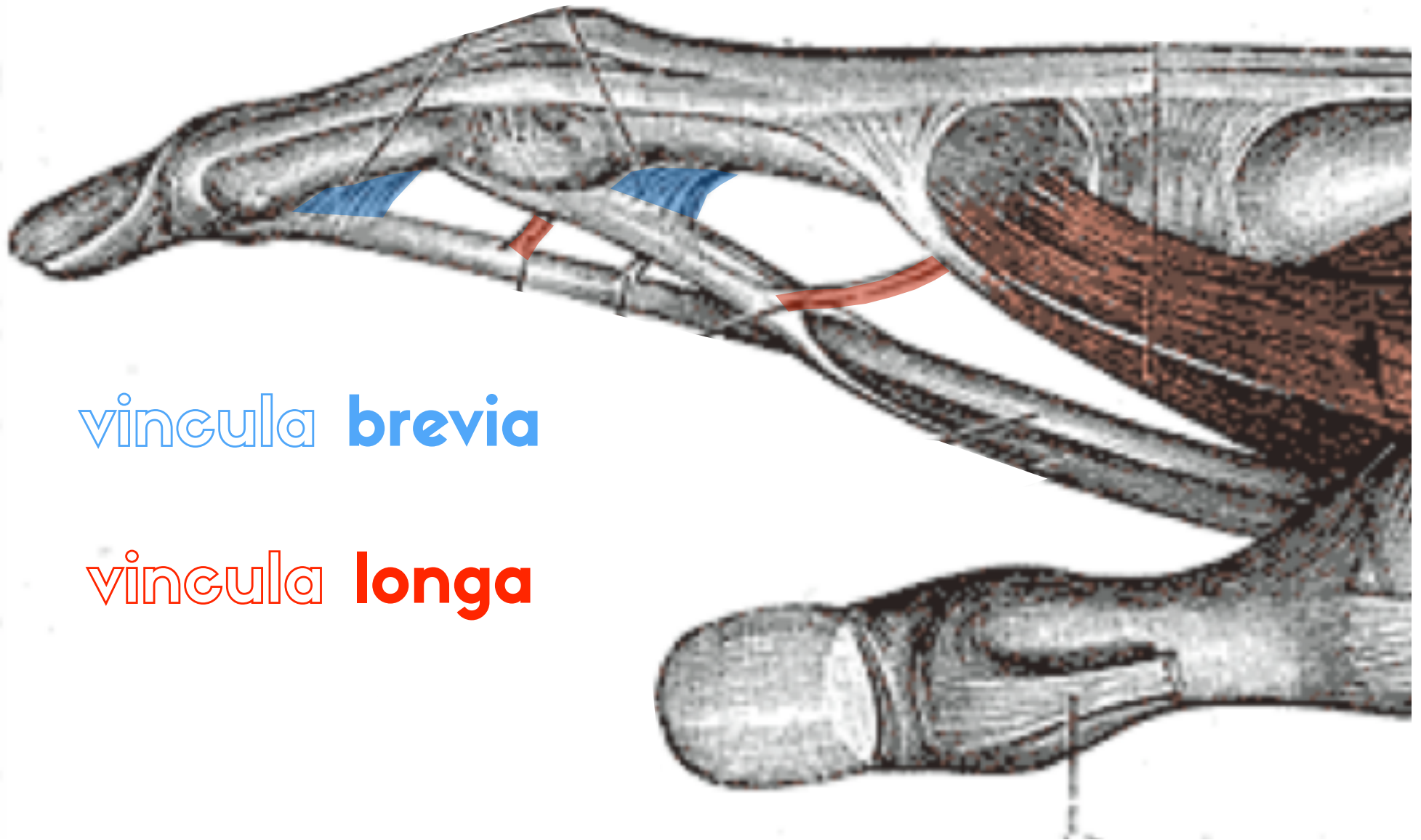

vincula **brevia**

vincula **longa**









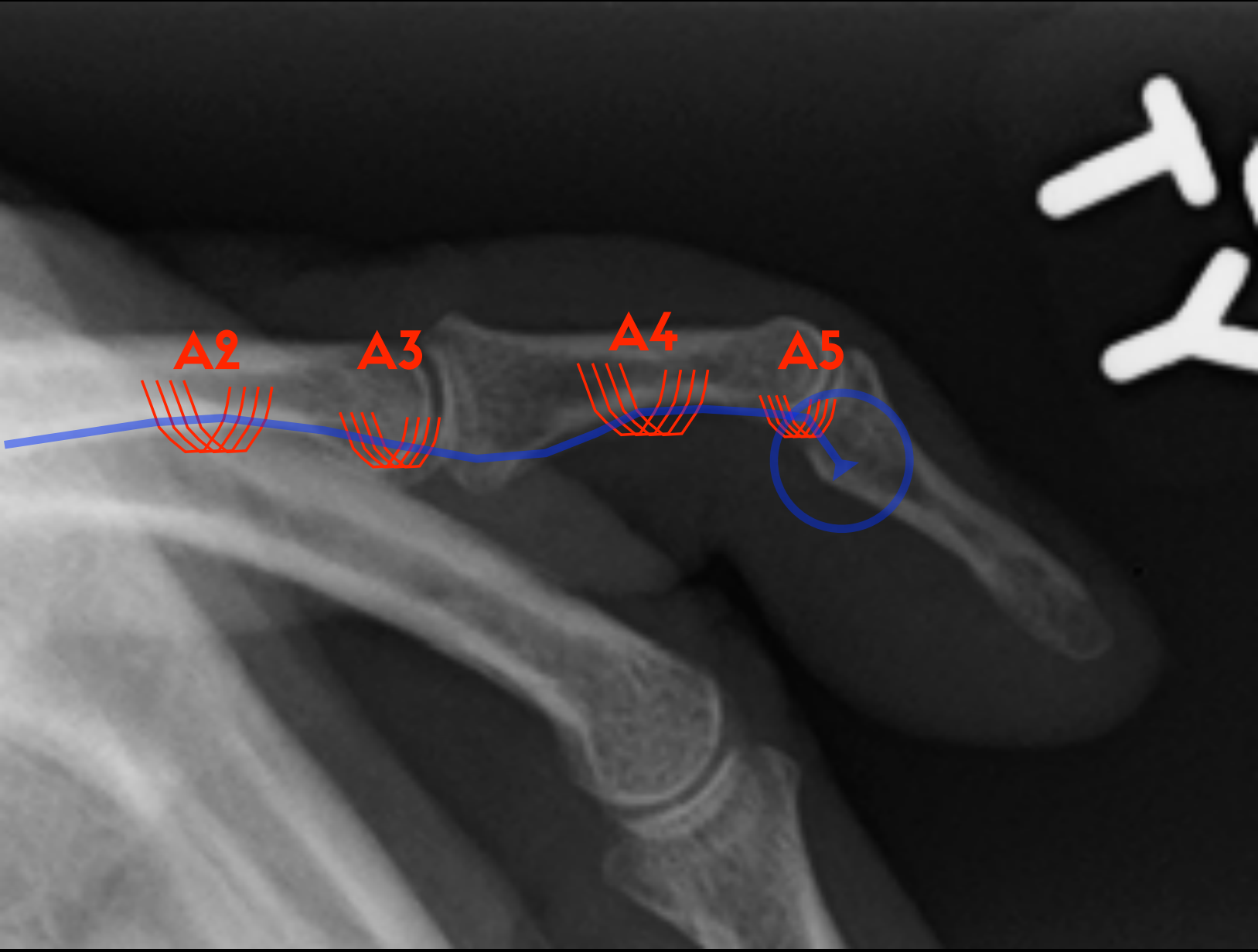

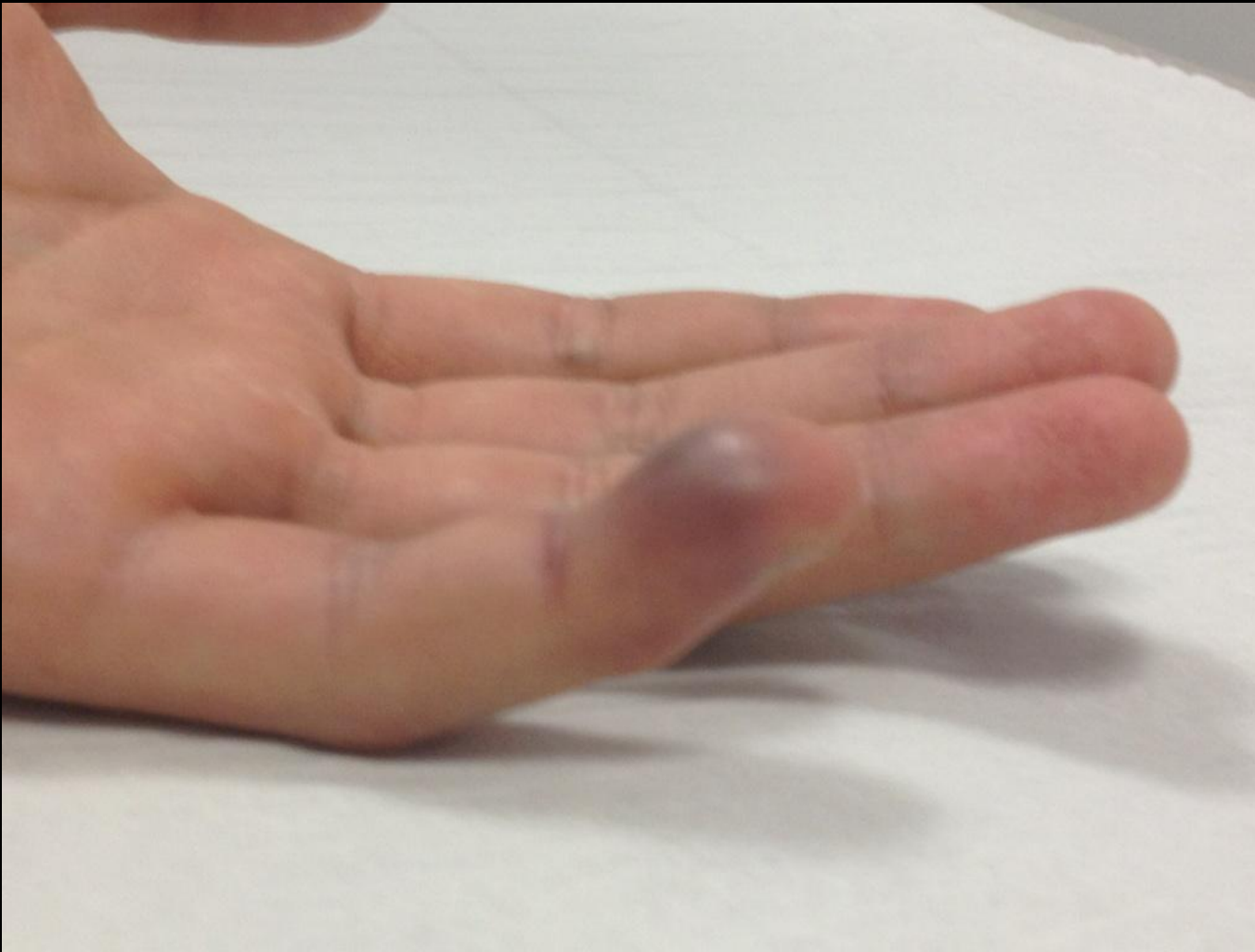

Case courtesy of Dr Salem Bauones, Radiopaedia.org, rID: 26251

Case courtesy of Dr Ian Bickle, Radiopaedia.org, rID: 26251





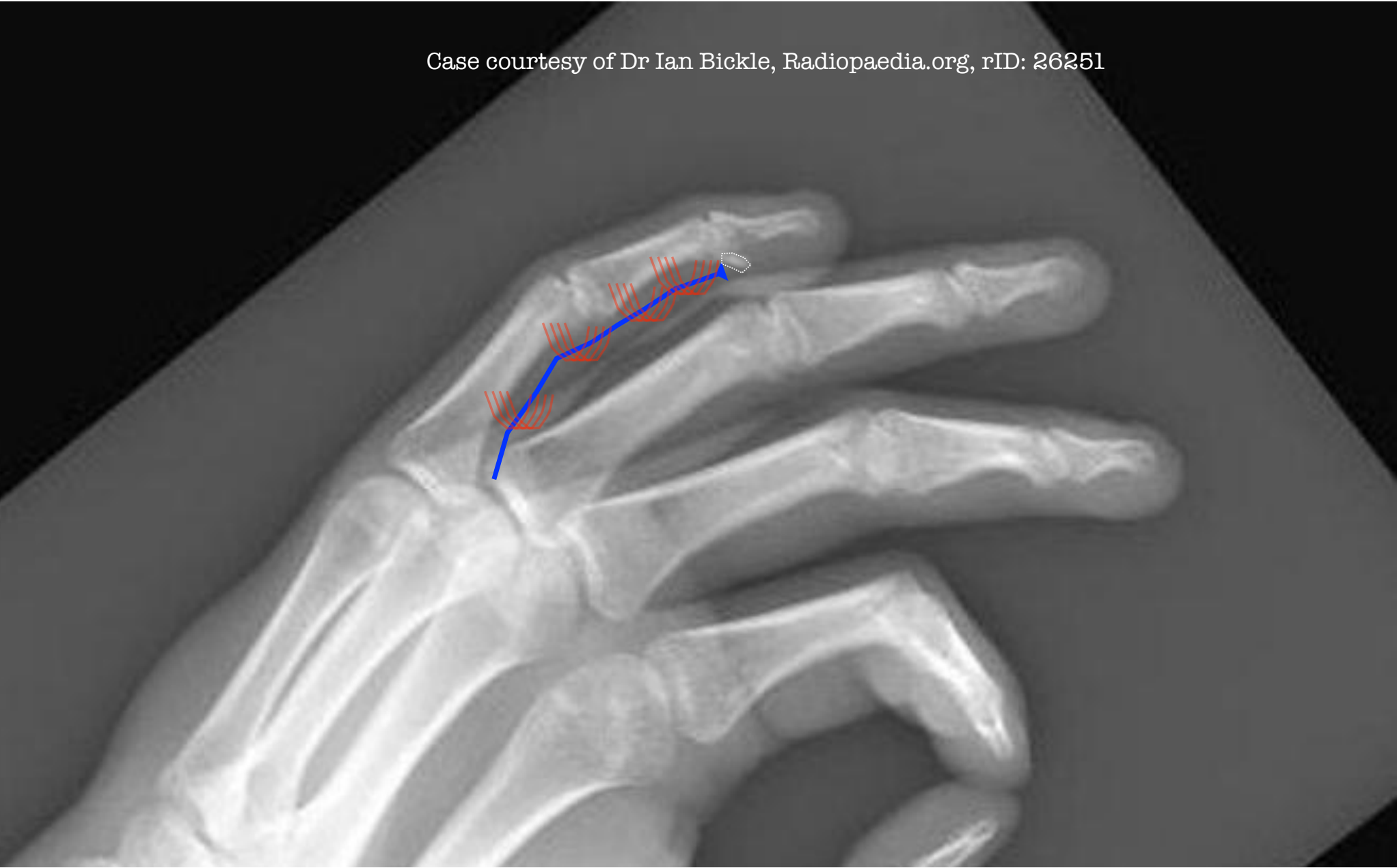

zone 1

zone 2

zone 3

zone 4

zone 5