the fingertip





"Thumbnail" by Kommissar - Own work. Licensed under CC0 via Commons - <https://commons.wikimedia.org/wiki/File:Thumbnail1.jpg#/media/File:Thumbnail1.jpg>



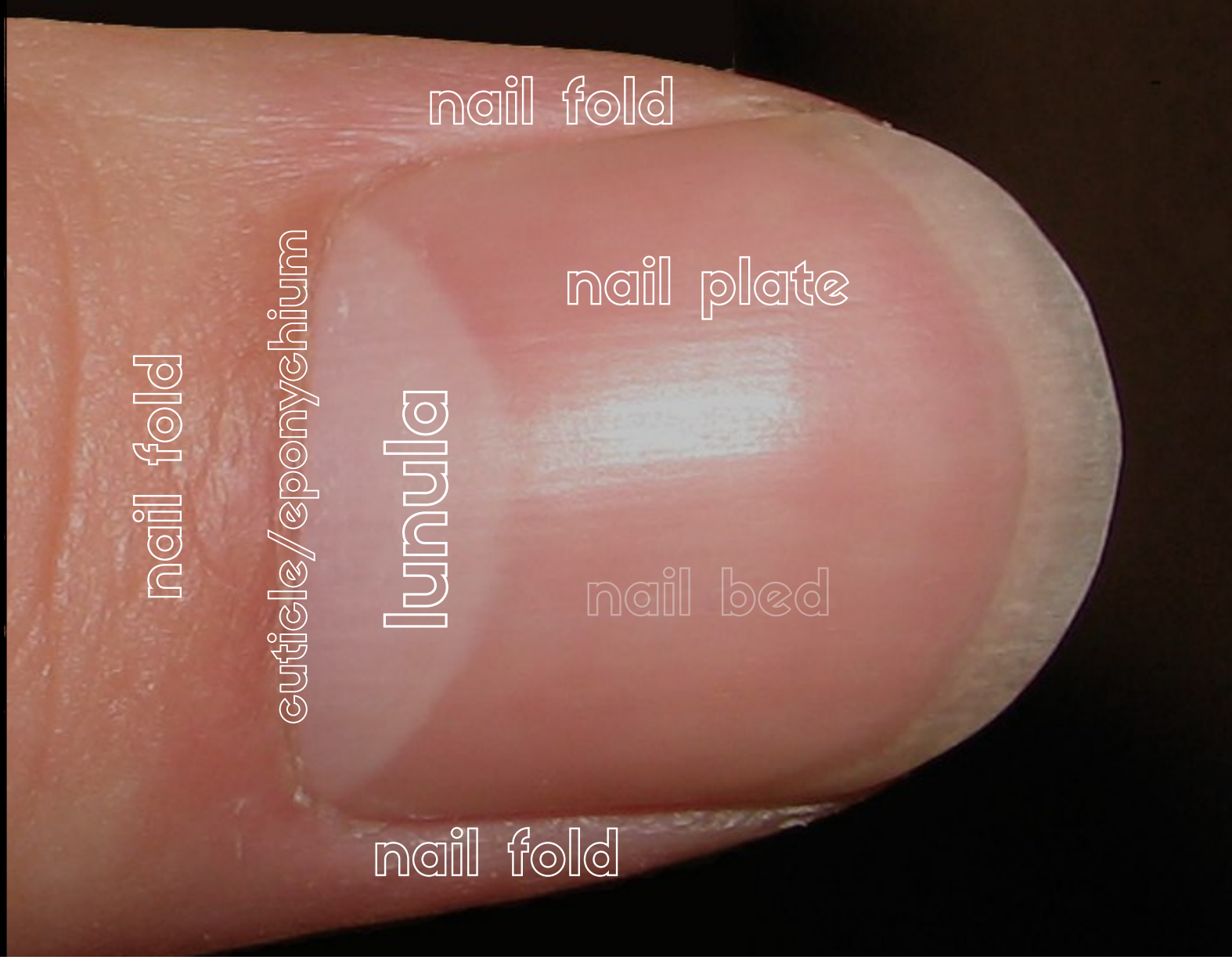

nail fold

cuticle/eponychium

lunula

nail fold

nail plate

nail bed

nail fold

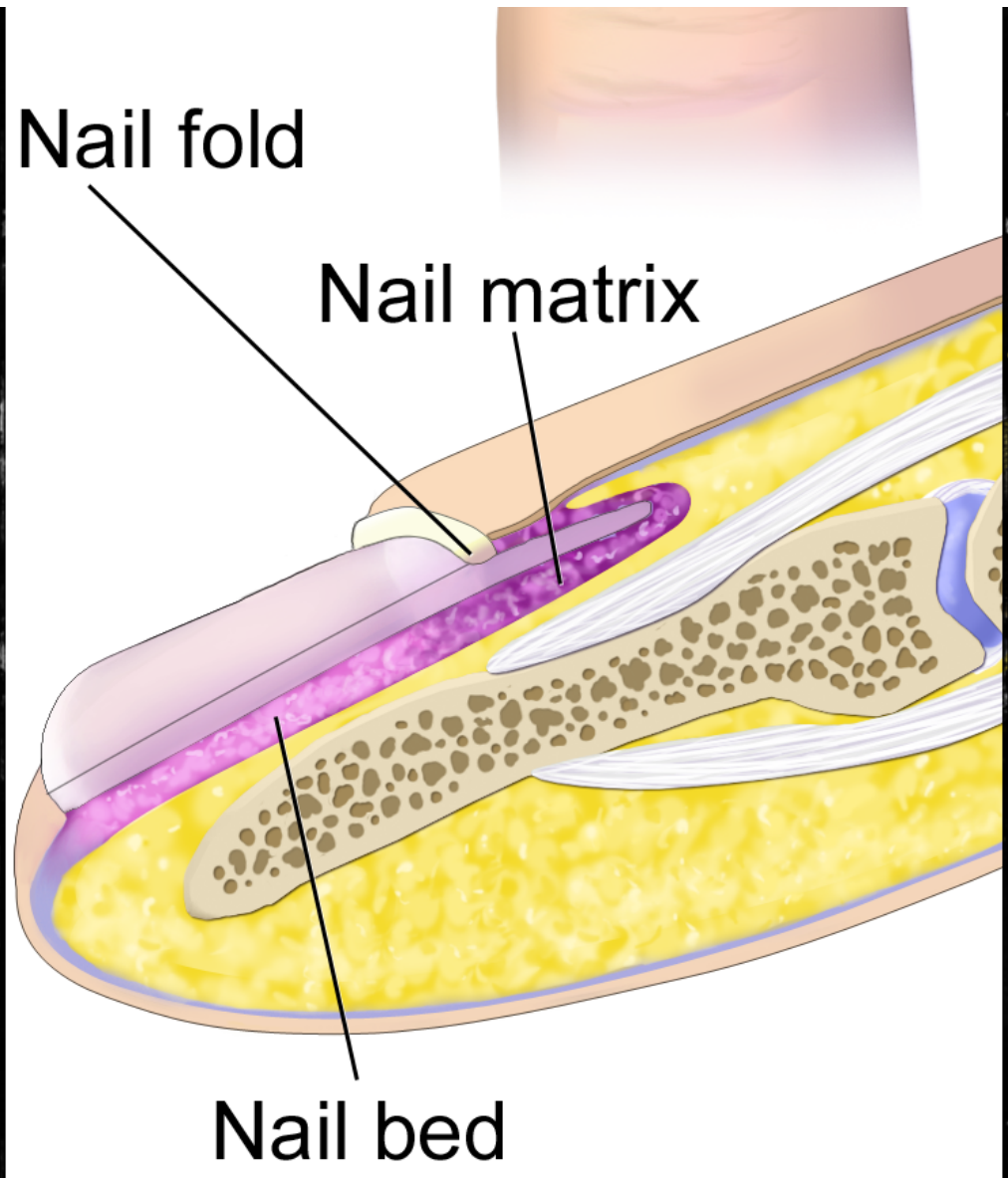

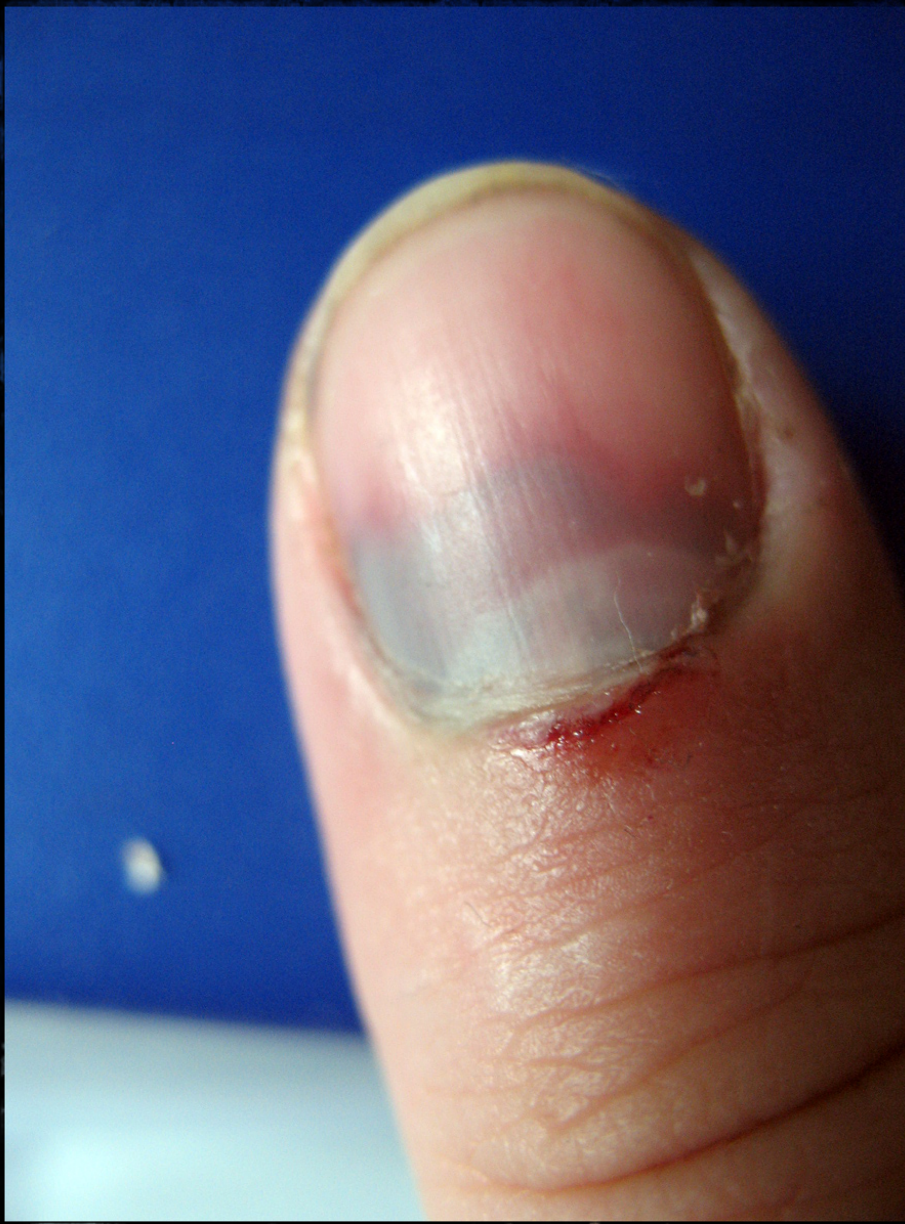

image via jmawork on Flickr CC license



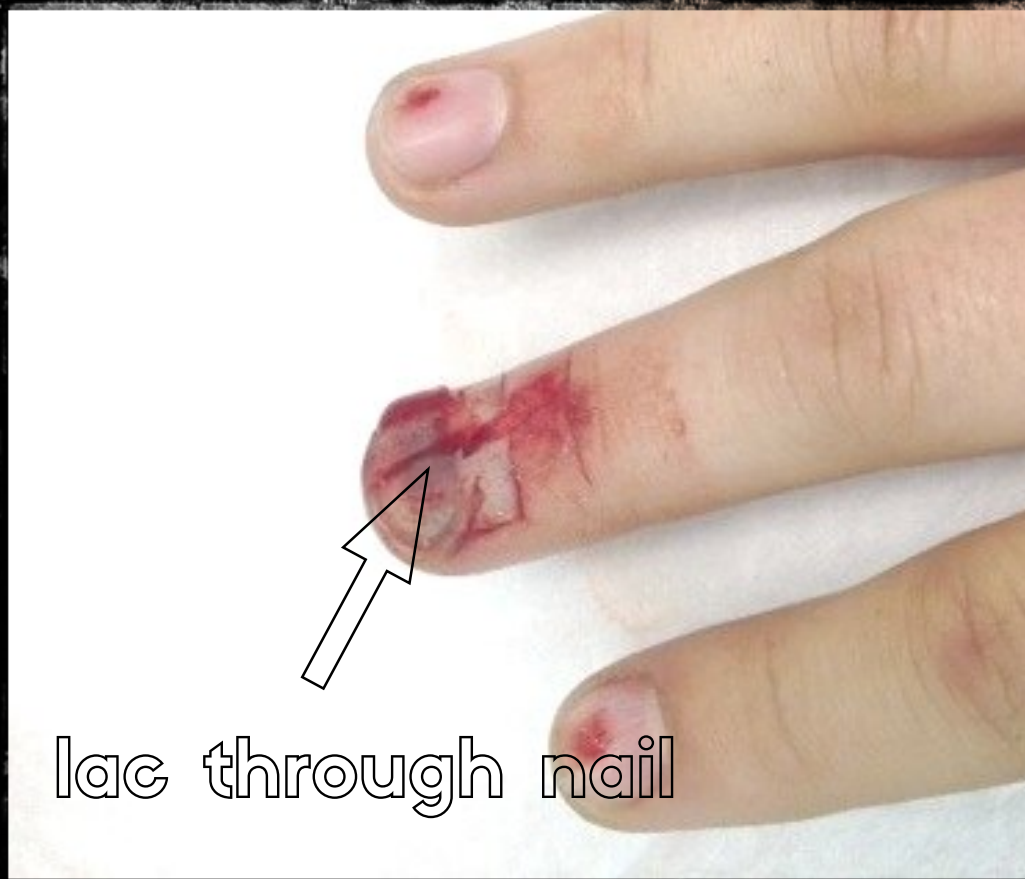

lac through nail



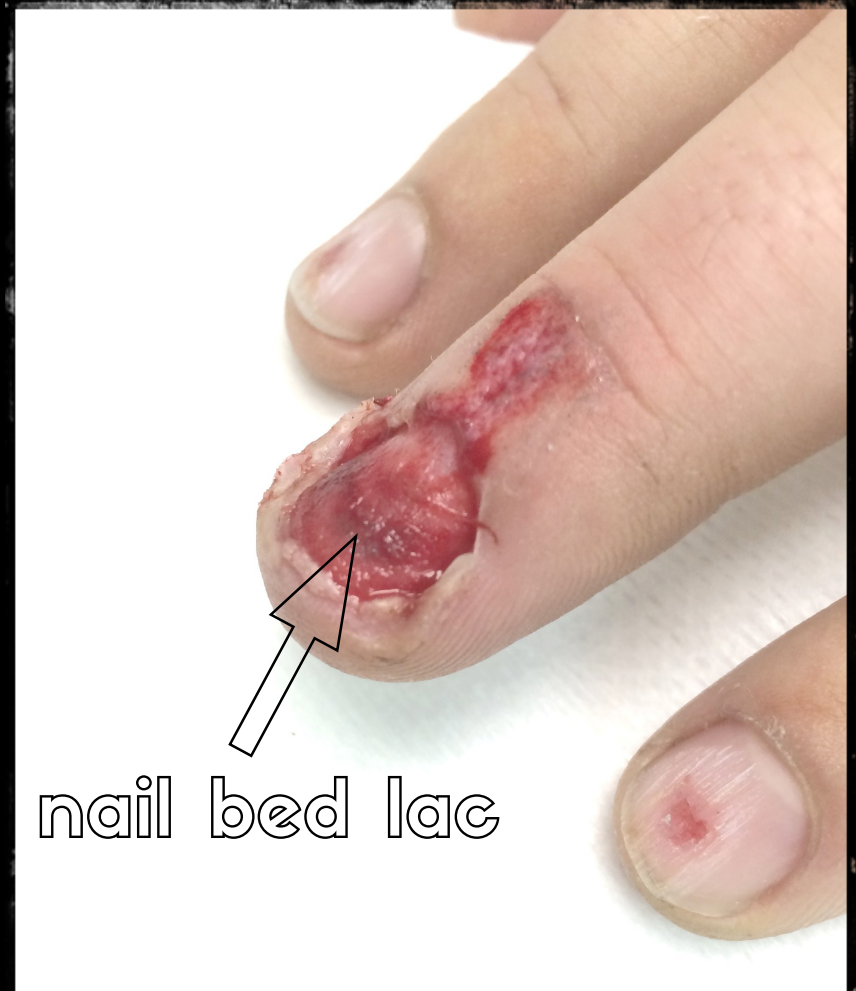

nail bed lac



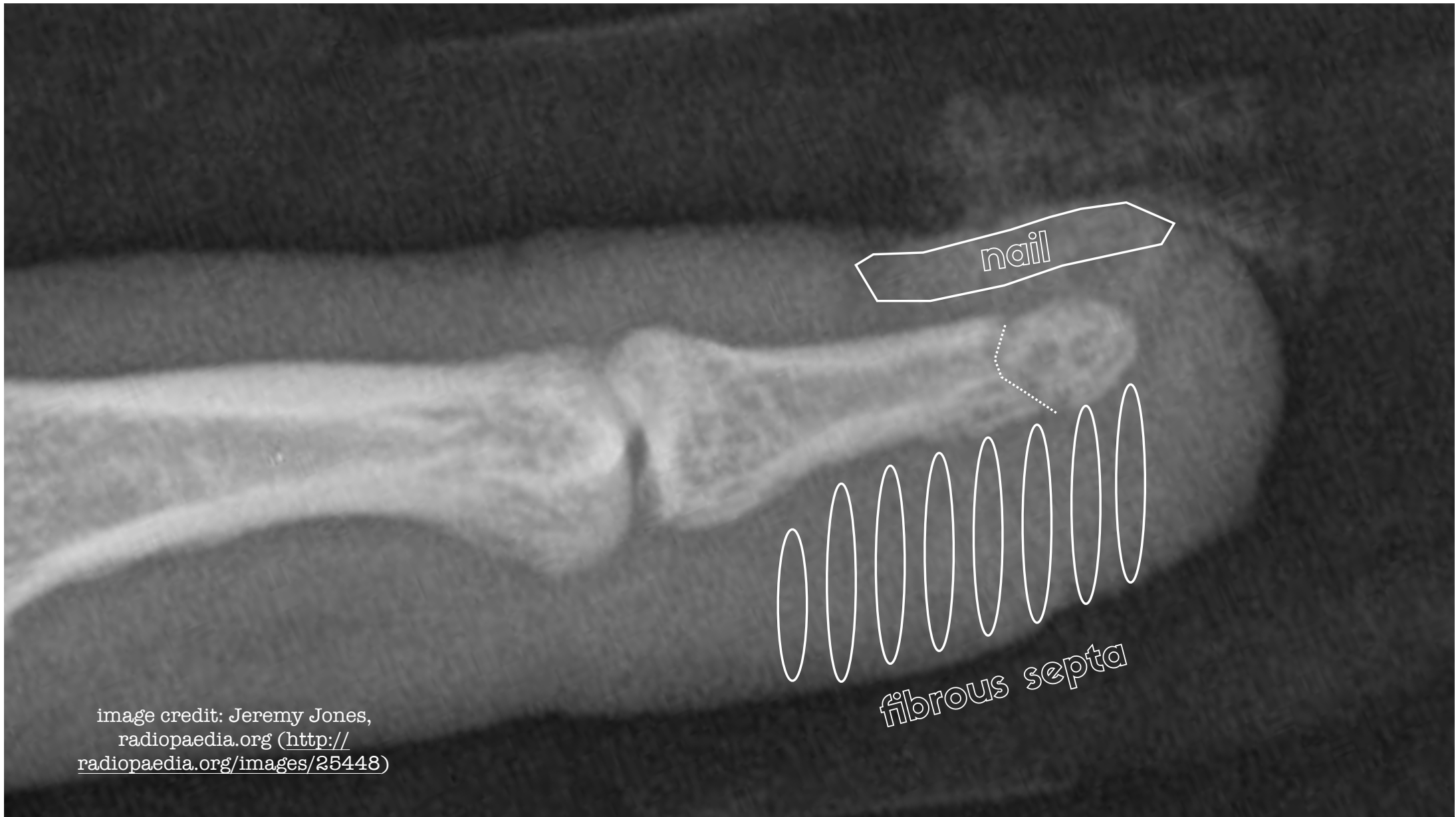

nail

fibrous septa

image credit: Jeremy Jones,
radiopaedia.org (<http://radiopaedia.org/images/25448>)

image credit: ciotog on wikipedia. CC license <https://commons.wikimedia.org/wiki/File:Paronychia.jpg>





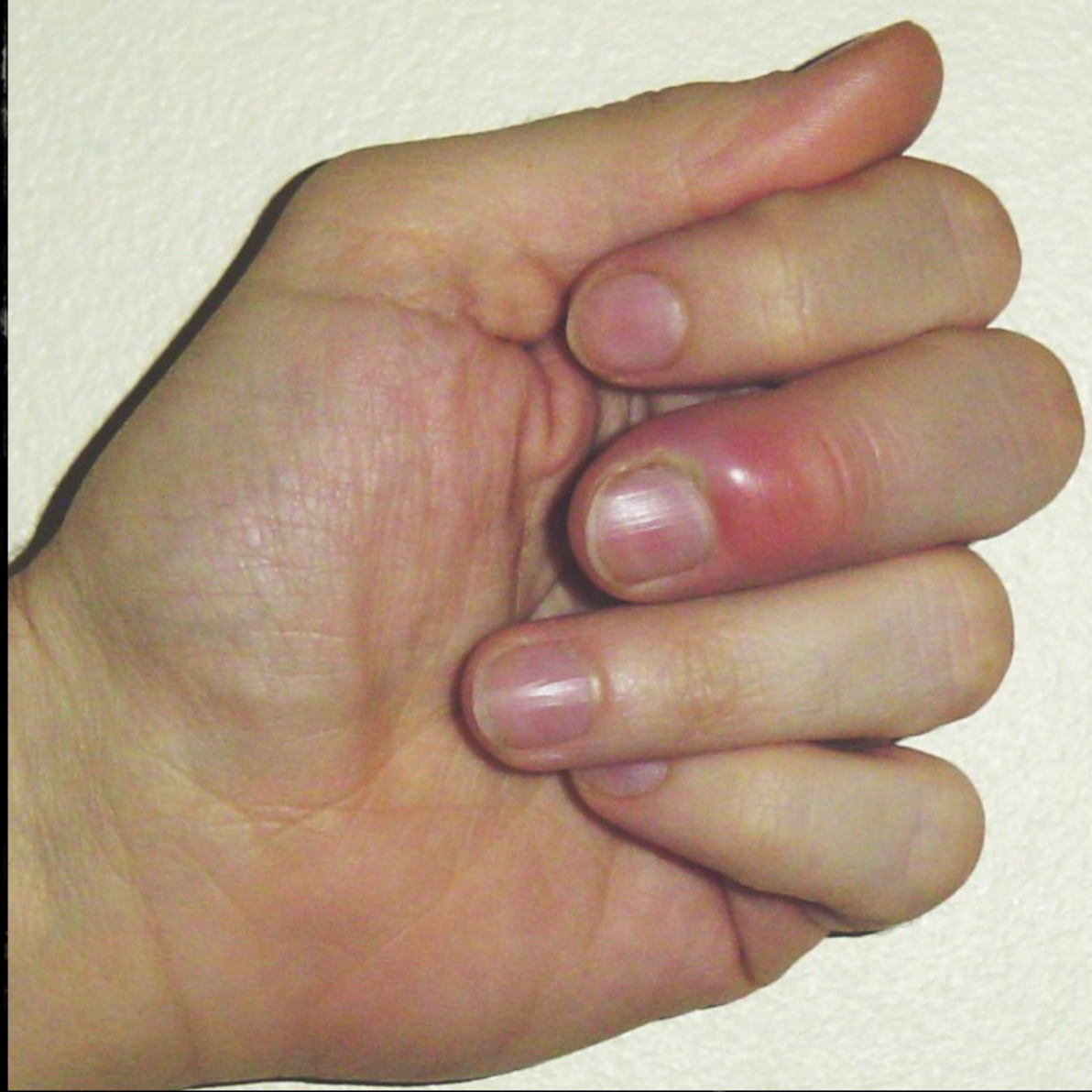

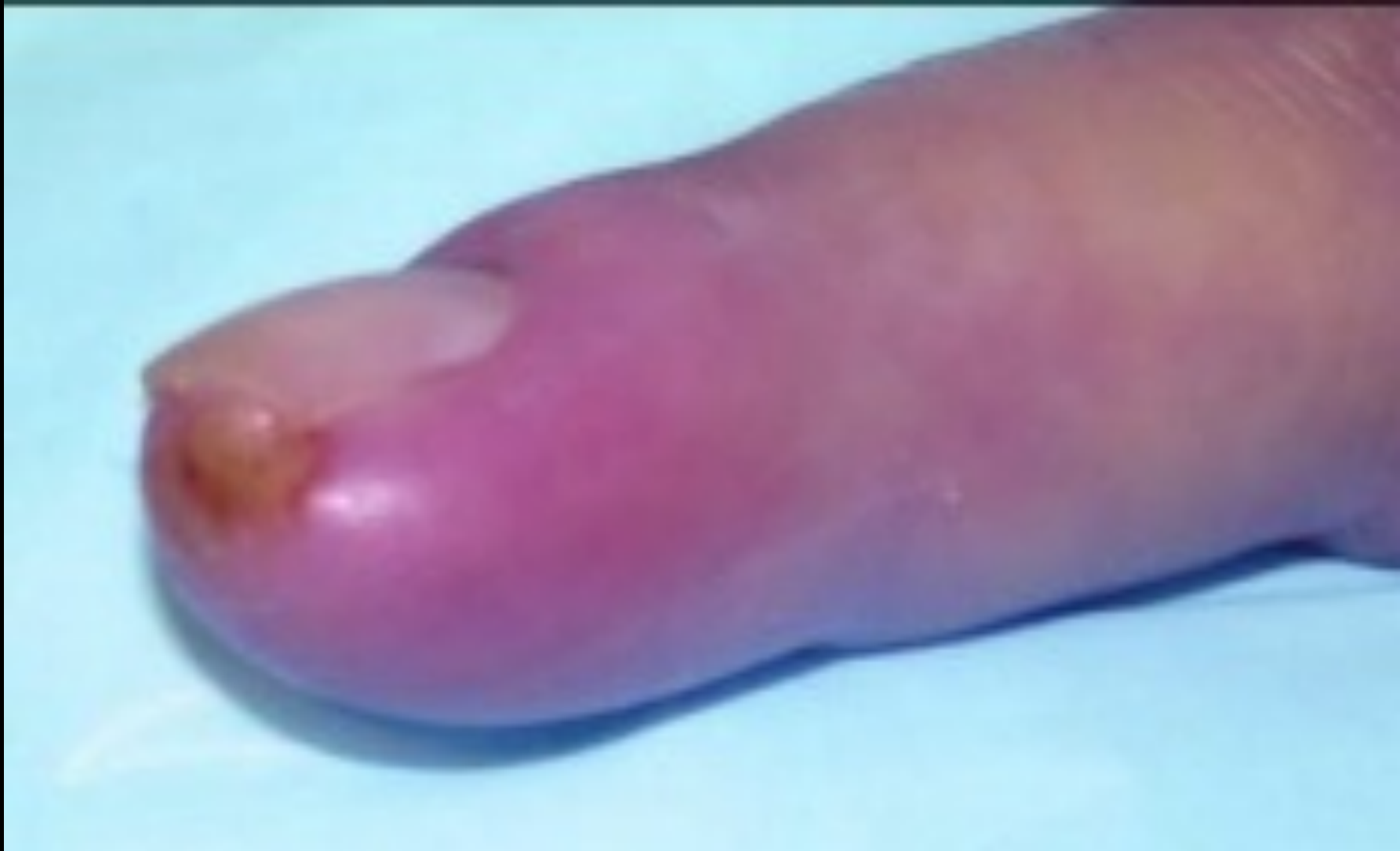

image credit: Clark DC, Open Access, <http://www.ncbi.nlm.nih.gov/pubmed/14677662>



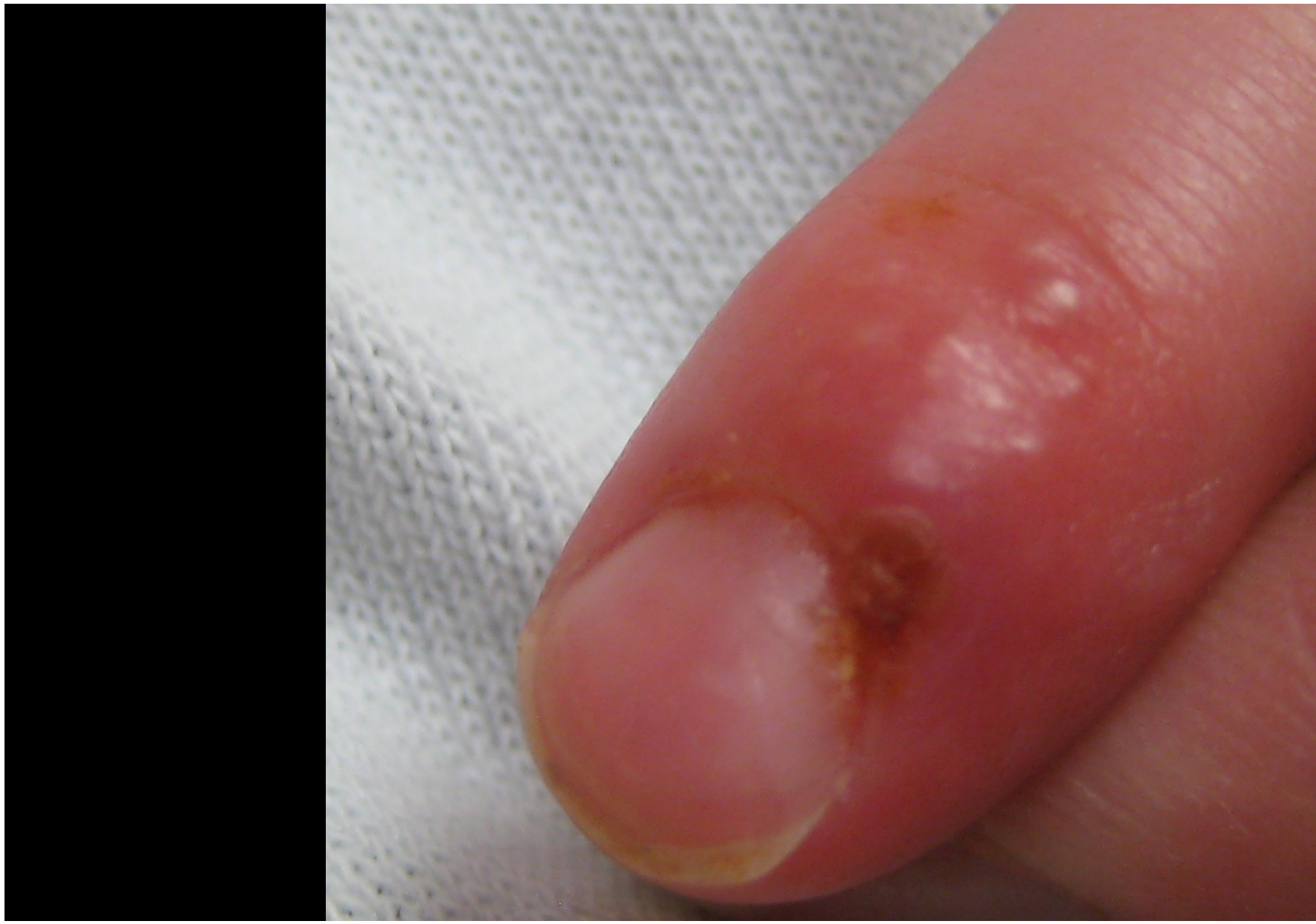

Image Credit: James Heilman, MD on Wikipedia. https://commons.wikimedia.org/wiki/File:Herpetic_whitlow_in_young_child.jpg